#### Syncope : An aerial view

**Geetha Haligheri** 







# Syncope: A conundrum



Geetha Haligheri Pediatric Cardiologist, Fetal Cardiologist Children's Mercy Hospital

#### **Overview**

- Definition
- Etiology
- Differential diagnosis
- Evaluation
- Management







## Syncope

- Sudden, brief loss of consciousness
- Loss of postural tone
- Spontaneous recovery
- Symptom, not a disease

#### Syncope

- Incidence: up to 50% of children experience at least 1 episode by 18 year of age
- Age group: Bimodal distribution
- 3% of all pediatric ER visits
- 90%-Simple vasovagal or neurally mediated syncope







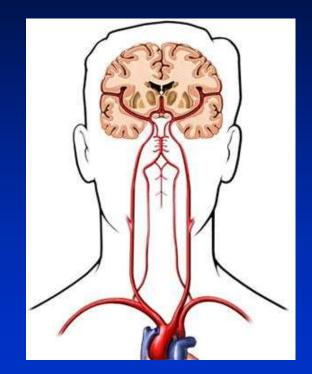

#### Causes



Primary cardiac electrical disturbances	
Long QT syndrome*	
Brugada syndrome*	
Familial catecholaminergic polymorphic ventricular tachycardia*	
Short QT syndrome*	
Preexcitation syndromes (such as Wolff Parkinson White)*	
Bradyarrhythmias (complete atrioventricular block, sinus node dysfunction)*	
Structural cardiac abnormalities	
Hypertrophic cardiomyopathy*	
Coronary artery anomalies*	
Arrhythmogenic right ventriclular dysplasia/cardiomyopathy*	
Valvar aortic stenosis*	
Dilated cardiomyopathy*	
Pulmonary hypertension*	
Acute myocarditis*	
Congenital heart disease*	
Heat illness*	
Anaphylaxis*	
Anaphylaxis <sup>*</sup> Vasovagal (neurocardiogenic) syndrome, including situational syncope (eg, cough micturation, hair combing, blood draw, intramuscular injection, or emotional stress	-
Vasovagal (neurocardiogenic) syndrome, including situational syncope (eg, cough	-
Vasovagal (neurocardiogenic) syndrome, including situational syncope (eg, cough micturation, hair combing, blood draw, intramuscular injection, or emotional stress	5)¶
Vasovagal (neurocardiogenic) syndrome, including situational syncope (eg, cough micturation, hair combing, blood draw, intramuscular injection, or emotional stress Breath holding spell <sup>¶</sup> Orthostatic hypotension due to volume depletion (hemorrhage, dehydration, prec	5)¶
Vasovagal (neurocardiogenic) syndrome, including situational syncope (eg, cough micturation, hair combing, blood draw, intramuscular injection, or emotional stress Breath holding spell <sup>¶</sup> Orthostatic hypotension due to volume depletion (hemorrhage, dehydration, preg anorexia nervosa) <sup>¶</sup> Drug effects or toxic exposure (eg, clonidine, typical antipsychotic agents, carbon	5)¶
Vasovagal (neurocardiogenic) syndrome, including situational syncope (eg, cough micturation, hair combing, blood draw, intramuscular injection, or emotional stress Breath holding spell <sup>¶</sup> Orthostatic hypotension due to volume depletion (hemorrhage, dehydration, preg anorexia nervosa) <sup>¶</sup> Drug effects or toxic exposure (eg, clonidine, typical antipsychotic agents, carbon monoxide, ethanol intoxication) <sup>¶</sup>	5)¶
Vasovagal (neurocardiogenic) syndrome, including situational syncope (eg, cough micturation, hair combing, blood draw, intramuscular injection, or emotional stress Breath holding spell <sup>¶</sup> Orthostatic hypotension due to volume depletion (hemorrhage, dehydration, preg anorexia nervosa) <sup>¶</sup> Drug effects or toxic exposure (eg, clonidine, typical antipsychotic agents, carbon monoxide, ethanol intoxication) <sup>¶</sup> Hypoglycemia <sup>*</sup>	5)¶
Vasovagal (neurocardiogenic) syndrome, including situational syncope (eg, cough micturation, hair combing, blood draw, intramuscular injection, or emotional stress Breath holding spell <sup>¶</sup> Orthostatic hypotension due to volume depletion (hemorrhage, dehydration, prec anorexia nervosa) <sup>¶</sup> Drug effects or toxic exposure (eg, clonidine, typical antipsychotic agents, carbon monoxide, ethanol intoxication) <sup>¶</sup> Hypoglycemia <sup>*</sup> Conditions that mimic syncope	5)¶
Vasovagal (neurocardiogenic) syndrome, including situational syncope (eg, cough micturation, hair combing, blood draw, intramuscular injection, or emotional stress Breath holding spell <sup>¶</sup> Orthostatic hypotension due to volume depletion (hemorrhage, dehydration, prec anorexia nervosa) <sup>¶</sup> Drug effects or toxic exposure (eg, clonidine, typical antipsychotic agents, carbon monoxide, ethanol intoxication) <sup>¶</sup> Hypoglycemia <sup>*</sup> Conditions that mimic syncope Seizure	5)¶
Vasovagal (neurocardiogenic) syndrome, including situational syncope (eg, cough micturation, hair combing, blood draw, intramuscular injection, or emotional stress Breath holding spell <sup>¶</sup> Orthostatic hypotension due to volume depletion (hemorrhage, dehydration, preg anorexia nervosa) <sup>¶</sup> Drug effects or toxic exposure (eg, clonidine, typical antipsychotic agents, carbon monoxide, ethanol intoxication) <sup>¶</sup> Hypoglycemia <sup>#</sup> Conditions that mimic syncope Seizure Migraine syndromes	5)¶
Vasovagal (neurocardiogenic) syndrome, including situational syncope (eg, cough micturation, hair combing, blood draw, intramuscular injection, or emotional stress Breath holding spell <sup>¶</sup> Orthostatic hypotension due to volume depletion (hemorrhage, dehydration, preg anorexia nervosa) <sup>¶</sup> Drug effects or toxic exposure (eg, clonidine, typical antipsychotic agents, carbon monoxide, ethanol intoxication) <sup>¶</sup> Hypoglycemia <sup>*</sup> Conditions that mimic syncope Seizure Migraine syndromes Hysterical faint	5)¶

Causes of syncope in children and adolescents

¶ Common causes.

**UpToDate**<sup>®</sup>





#### **Types of Syncope**

- Situational
- Young
- Neurocardiogenic
- Cardiac
- Orthostatic
- Psychological
- Endocrine









### Etiology

#### **Disorders of blood flow and vascular tone**

- Vasovagal
- Orthostatic hypotension
- Situational
- Carotid sinus syncope







**Cerebrovascular causes** 

Vertebrobasilar insufficiency

#### Cardiovascular disorders

- Arrhythmias
- Structural/obstructive disorders
- **Others that mimic syncope**
- Seizures
- Metabolic
- Psychogenic





#### Vasovagal Syncope

- Most common cause
- Bimodal distribution
- Precipitating factors
- Prodrome features





### Pathophysiology







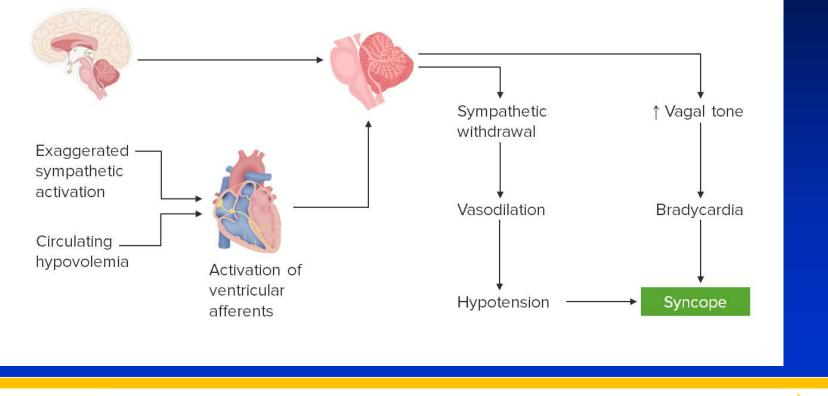

#### **Diagnosing the cause**

- History is the key
- Physical exam
- Evaluation







#### **Historical aspects**

- Number of episodes
- Prodrome
- Preceding events
- Witnessed event
- Recovery/post event period
- Fam hx/ PMHx/Medications







#### **Diagnostic evaluation**







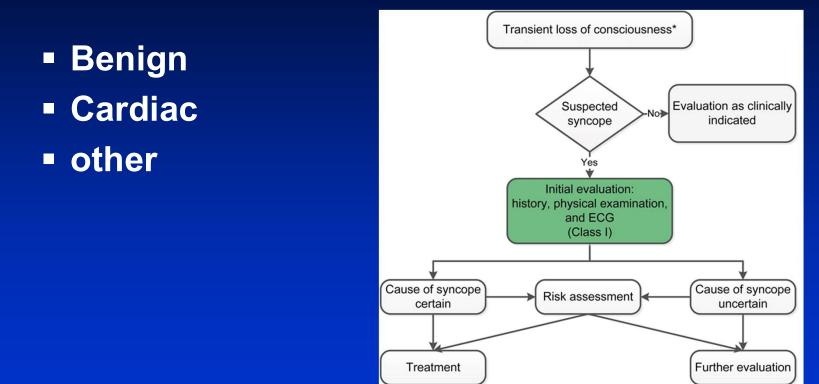

#### **Evaluation**

- PE
- ECG
- Baseline labs
- ? Tilt table
- Further testing





#### **Tilt table testing**



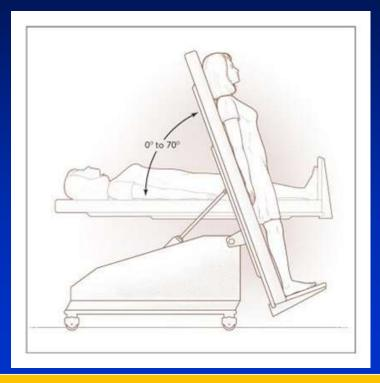

- Neurocardiogenic or vasovagal syncope
- Positive test
- Specificity is 90%
- Sensitivity is uncertain





### Treatment

- Non-pharmacological
- Avoid triggers
- Hydration
- Salt supplementation
- Specific exercises
- Compression stockings





### **Orthostatic Hypotension**

- Clinical presentation
- Drop in SBP≥ 20mm Hg or reflex tachycardia
  >20bpm
- 55% in elderly
- Triggers







#### POTS!!!

- Postural Orthostatic Tachycardia syndrome
- Form of dysautonomia
- Not orthostatic hypotension
- Very common
- Symptoms are similar but
- No clear etiology found





### Treatment

- Volume repletion
- Adjustment of medications
- Fludrocortisone or Midodrine
- Beta blockers
- Autonomic dysfunction
  - Salt/fluid regime
  - Waist high stockings
  - Abdominal binders

### **Cardiac Syncope**

- Structural heart disease
- Arrhythmias
  - Brady
  - Tachy
- Conduction disorders









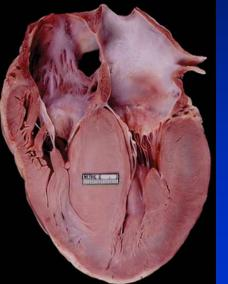

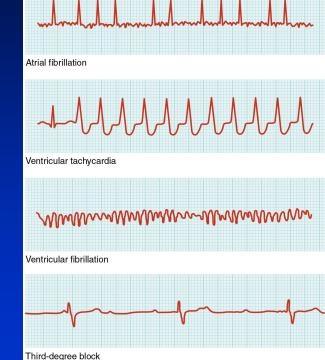

#### Case

- 17y/o male presents with syncope 10x day, now in a wheelchair in your office
- Started 6 months ago after "mono" like illness
- Homebound from school









#### **Physical exam**

# ECG-normalPOTS vitals

#### \*\* positive

Lying 10 Minutes Systolic BP-POTS : 110 Lying 10 Minutes Diastolic BP-POTS : 52 Lying 10 Minutes HR-POTS : 73 bpm Standing 1 Minute Systolic BP-POTS : 107 Standing 1 Minute Diastolic BP-POTS : 54 Standing 1 Minute HR-POTS : 97 bpm Standing 2 Minutes Systolic BP-POTS : 104 Standing 2 Minutes Diastolic BP-POTS : 59 Standing 2 Minutes HR-POTS : 115 bpm Standing 5 Minutes Systolic BP-POTS : 105 Standing 5 Minutes Diastolic BP-POTS : 48 Standing 5 Minutes Diastolic BP-POTS : 48 Standing 5 Minutes HR-POTS : 131 bpm \*\* Had to stop because of symptoms , distraction during vitals prevented syncope "events"

during vitals prevented syncope "events"







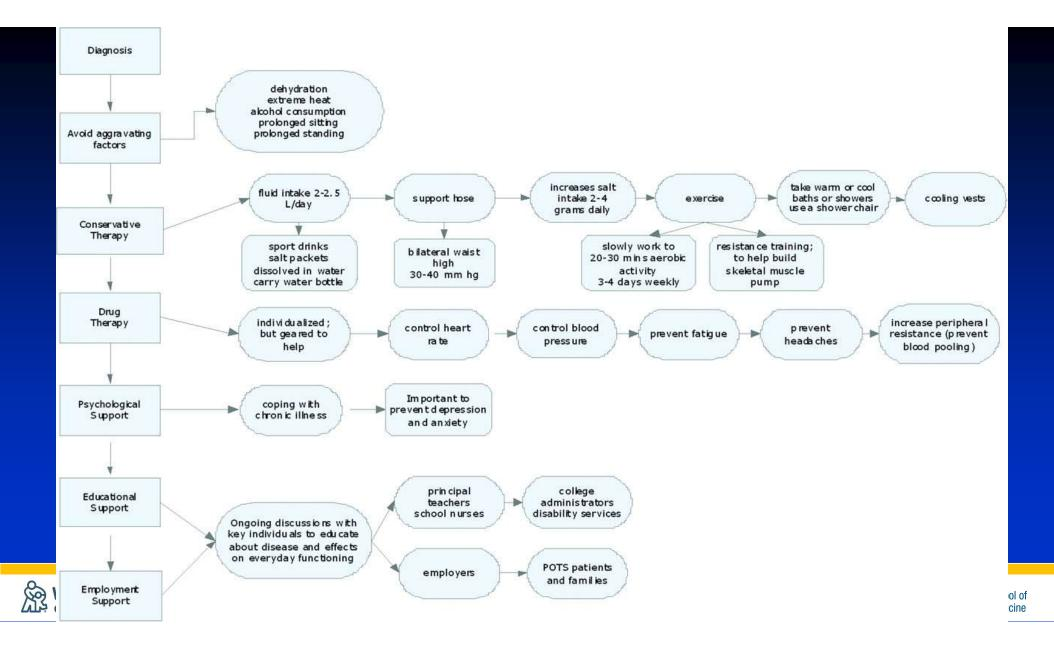

#### Case 2

- 14 y/o male passes out while swimming in a meet at school
- He says he felt "weird before"
- PMHx/Medications- none
- Family history unknown, adopted

















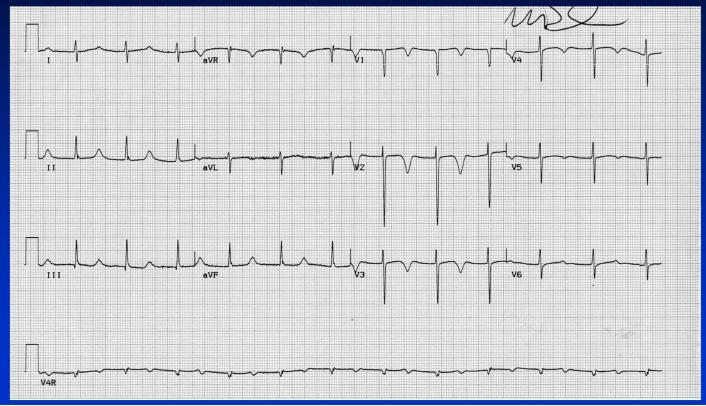

#### **Cardiac causes**

#### Causes of syncope in children and adolescents

Primary cardiac electrical disturbances

Long QT syndrome\*

Brugada syndrome\*

Familial catecholaminergic polymorphic ventricular tachycardia\*

Short QT syndrome\*

Preexcitation syndromes (such as Wolff Parkinson White)\*

Bradyarrhythmias (complete atrioventricular block, sinus node dysfunction)\*





#### **Take Home Message**

- Remember the "3 groups"
- Good history and Physical
- ECG
- Other tests







#### Thank you

ghaligheri@cmh.edu











- Yancy et al. ACC/AHA/HRS Guideline for the Evaluation and Management of Patients with Syncope: Executive Summary. A report of the American College of Cardiology/American Heart Association Task Force on Clinical Practice Guidelines and the Heart Rhythm Society. 2017
- Lewis DA et al. Syncope in the pediatric patient. The cardiologists perspective. Pediat Clin North Am 1999.
- Friedman et al. Chest pain and syncope in children; a practical approach to the diagnosis of cardiac disease. J. Pediatrics 2013.
- Brignole m et al. New concept in the assessment of syncope. J A Col of Card. 2012
- Malasana et al. The prevalence and cost of the faint and fall problem in the state of Utah. Pacing Clin. EP. 2011
- Brignole et al. 2018 ESC Guidelines for the diagnosis and management of syncope. European Heart Journal.
- https://crediblemeds.org/pdftemp/pdf/CombinedList.pdf
- Sheldon R, Raj SR, Rose MS, et al. POST 2 Investigators. Fludrocortisone for the prevention of vasovagal syncope: A randomized, placebo-controlled trial. J Am Coll Cardiol. 2016;68:1–9. DOI: 10.1016/j.jacc.2016.04.030.
- Izcovich A, Gonzalez Malla C, Manzotti M, et al. Midodrine for orthostatic hypotension and recurrent reflex syncope: A systematic review. Neurology. 2014;83:1170–7. DOI: 10.1212/WNL.00000000000815
- Sheldon RS, Morillo CA, Klingenheben T, et al. Age-dependent effect of beta-blockers in preventing vasovagal syncope. Circ Arrhythm Electrophysiol. 2012;5:920–6. DOI: 10.1161/CIRCEP.112.974386.
- Takata TS, Wasmund SL, Smith ML, et al. Serotonin reuptake inhibitor (Paxil) does not prevent the vasovagal reaction associated with carotid sinus massage and/or lower body negative pressure in healthy volunteers. Circulation. 2002;106:1500
- Brignole M., Moya A., de Lange F.J., et. al.: 2018 ESC guidelines for the diagnosis and management of syncope. Eur Heart J 2018; 39: pp. 1883-1948.
- Etheridge SP, Escudero CA, Blaufox AD, et al. Life-threatening event risk in children with Wolff-Parkinson-White syndrome: a multicenter international study. *JACC: Clin Electrophysiol* 2018;4:433-44.
- Executive summary: HRS/EHRA/APHRS expert consensus statement on the diagnosis and management of patients with inherited primary arrhythmia syndromes | EP Europace | Oxford Academic (oup.com)



