## Elevated LFTs: Fatty Liver & Beyond

ERICA TURSE DAILEY, DO MPH PREMIER GASTROENTEROLOGY OF KANSAS CITY

### OBJECTIVES

- 1. Define and identify acute liver failure, acute liver injury and chronic liver disease
- 2. Review the differential diagnoses for elevated liver enzymes in a cholestatic pattern
- 3. Review the differential diagnoses for elevated liver enzymes in a hepatocellular pattern

### ACUTE LIVER INJURY

Acute liver injury (ALI): "acute derangement in liver function tests associated with liver-related coagulopathy, in the absence of underlying chronic liver disease (CLD)"<sup>1</sup>

### ACUTE LIVER FAILURE

Acute Liver Failure: Acute liver injury <u>PLUS</u> hepatic encephalopathy (HE), <u>AND</u> an elevated prothrombin time/international normalized ratio (PT/INR).

#### CHRONIC LIVER DISEASE

- "progressive deterioration of liver functions"
- "This is a continuous process of inflammation, destruction, and regeneration of liver parenchyma leading to fibrosis and cirrhosis"
- Generally considered 6+ months

### DIFFERENTIAL DIAGNOSES FOR HYPERBILIRUBINEMIA

Mechanism of Action	Examples
Decreased hepatocellular uptake	Drugs (rifampin, cyclosporine, etc.)
Decreased conjugation	Gilbert syndrome, Crigler-Najjar syndrome, physiologic jaundice of the newborn, drugs (indinavir, atazanavir etc)
Isolated conjugated or mixed hyperbilirubinemia	Dubin-Johnson syndrome, Rotor syndrome

#### R Value

- The R value (also known as the R factor) can be used to help determine the likely type of liver injury (hepatocellular versus cholestatic) in patients with elevated aminotransferases and alkaline phosphatase.
- R value = (ALT ÷ ULN ALT) / (alkaline phosphatase ÷ ULN alkaline phosphatase)
- The R value is interpreted as follows:
  - ► ≥5: Hepatocellular injury
  - >2 to <5: Mixed pattern
  - ► ≤2: Cholestatic injury

### DIFFERENTIAL DIAGNOSES FOR ELEVATED LFTS IN A CHOLESTATIC PATTERN

- Disproportionate elevation in the alkaline phosphatase (ALP) compared with the serum aminotransferases (AST and ALT)
  - Serum bilirubin may be elevated

Mechanism of Action	Examples
Infiltrative diseases	Granulomatous diseases such as mycobacterial infections, sarcoidosis, lymphoma, granulomatosis with polyangiitis (Wegner's), amyloidosis, malignancy
Cholangiocyte injury	Primary biliary cholangitis, graft-versus host disease, cystic fibrosis, drugs (erythromycin, Bactrim)
Bile Duct Diseases	primary sclerosing cholangitis, AIDS cholangiopathy. Chemotherapy/chemoembolization, strictures (surgical or malignant)
Extrinsic compression	Neoplasms (pancreatic, cholangiocarcinoma, HCC, etc)
Vascular	Aneurysm, cavernous transformation of the portal vein
Miscellaneous conditions	Benign recurrent intrahepatic cholestasis, drugs (estrogens, anabolic steroids), TPN, bacterial or viral (EBV, CMV) infections, paraneoplastic syndromes, intrahepatic cholestasis of pregnancy

#### Primary Biliary Cholangitis

- Autoimmune disease
- Predominantly middle-aged women with around 50 years old
  - ▶ 5-10% men
- Symptoms include pruritus, fatigue, jaundice, xanthelasma
- Elevated ALP > 1.5 UNL and Positive AMA
- Characterized by intrahepatic bile duct destruction
  - "ductopenia" and "florid duct lesion"
- Treatment with ursodiol to try to normalize ALP and if unsuccessful obeticholic acid (Ocaliva)
- Associated with osteopenic bone disease, fat soluble vitamin deficiency, hypercholesterolemia, and steatorrhea

### Primary Sclerosing Cholangitis

- Autoimmune disease
- Young men (usually 3<sup>rd</sup> or 4<sup>th</sup> decade of life) with wide variety of symptoms
- Inflammation and fibrosis of the intra- or extrahepatic bile ducts or both
  - characteristic bile duct lesion is a fibro-obliterative process that may lead to an "onion-skin" appearance of concentric fibrosis surrounding medium-sized bile ducts
- Associated with IBD
- Diagnosed with MRCP or ERCP and classically appears as "bead on a string"

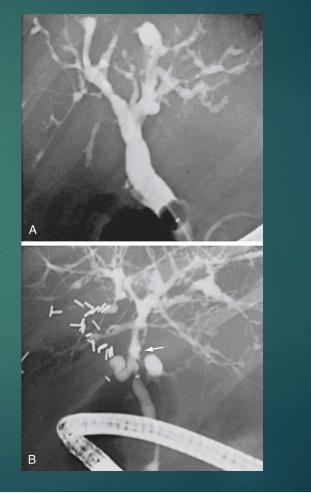

### Drug induced liver injury (DILI)

- Anabolic steroids
- ► Estrogens
- Cholestatic hepatitis
- Angiotensin-converting enzyme inhibitors: captopril, enalapril
- Antimicrobials: amoxicillin-clavulanic acid, ketoconazole
- Azathioprine
- Chlorpromazine
- NSAIDs: sulindac, piroxicam
- Allopurinol
- Antibiotics: sulfonamides
- Antiepileptics: carbamazepine, phenytoin

- Cardiovascular agents: hydralazine, procainamide, quinidine
- Phenylbutazone
- Amoxicillin-clavulanic acid
- Chlorpromazine
- Dicloxacillin
- ► Flucloxacillin
- Macrolides

# Intrahepatic cholestasis of pregnancy

### DIFFERENTIAL DIAGNOSES FOR ELEVATED LFTS IN A HEPATOCELLULAR PATTERN

- Disproportionate elevation in the serum aminotransferases compared with the alkaline phosphatase
- Serum bilirubin may be elevated
- Tests of synthetic function may be abnormal

### HEPATOCELLULAR PATTERN

<u>Chronic, Mild Elevations, ALT &gt; AST</u> (<150 U/L OR 5 × Normal)	Severe, Acute Elevations, ALT > AST (>1000 U/L OR > 20-25 × Normal)
a 1 - Antitrypsin deficiency	Acute bile duct obstruction
Autoimmune hepatitis	Acute Budd-Chiari syndrome
Chronic viral hepatitis (B, C, and D)	Acute viral hepatitis
Hemochromatosis	Autoimmune hepatitis
Medications and toxins	Drugs and Toxins
Steatosis and steatohepatitis	Hepatic artery ligation
Wilson disease	Ischemic hepatitis
Celiac disease	Wilson disease
Hyperthyroidism	

### HEPATOCELLULAR PATTERN

<u>Severe, Acute Elevations, AST &gt; ALT</u> (>1000 U/L OR >20-25 × Normal)	<u>Chronic, mild elevations, AST &gt; ALT (&lt;150 U/L, &lt;5 × normal)</u>
Medications or toxins in a patient with underlying alcohol-associated liver injury	Alcohol-associated liver injury (AST/ALT>2:1, AST nearly always <300 U/L)
Acute rhabdomyolysis	Cirrhosis
	Hypothyroidism
	Myopathy
	Strenuous exercise

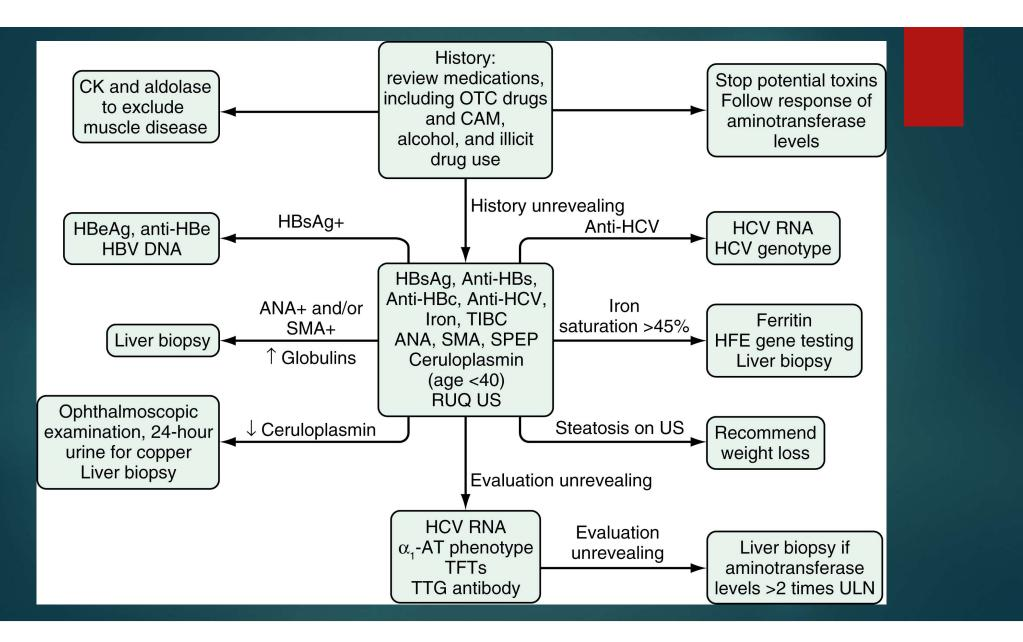

#### a 1 - Antitrypsin deficiency

- Affects the lungs, liver and skin
- Alpha 1 antitrypsin is a serine protease inhibitor that is produced in hepatocytes
- Autosomal co-dominant inheritance of mutations in the A1AT gene
- Two alleles associated with liver disease Z and M
- Liver disease is seen in patients with PiZZ homozygotes and PiMZ
- Transplant is curative

#### Autoimmune hepatitis

- Interface hepatitis (lymphoplasma cell infiltration and lobar hepatitis with centrilobular necrosis) with clinical laboratory findings
- Elevated AST, ALT, IgG concentrations commonly seen
- ► Two types:
  - Type 1 positive ANA and or Smooth Muscle Ab (SMA)
  - Type 2 positive Liver Kidney Microsome type 1 (anti-LKM1) or Soluble liver antigen (anti-SLA)
- Treatment includes steroids, azathioprine, mycophenolate mofetil
- Revised Original Score for Autoimmune Hepatitis (AIH) on MDCalc (score >15)

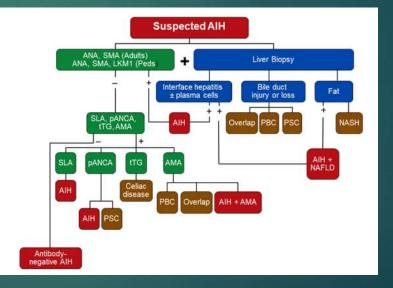

#### Hemochromatosis

One of the most common genetic disorders in Caucasians

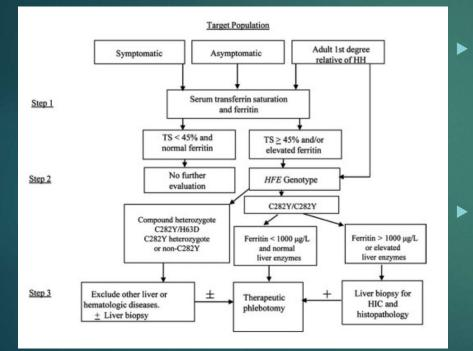

- ► HFE-related
  - ► (C282Y/C282Y, C282Y/H63D, or C282y/S65C)
  - Screen first degree relatives

#### Non-HFE related

- ▶ Hemojuvelin
- ► Transferrin receptor-2
- ► Ferroportin
- ▶ Hepcidin
- African iron overload
- Secondary Iron Overload
  - Iron loading anemias
  - Parental iron overload
  - Chronic liver disease
  - Dysmetabolic iron overload

#### Wilson disease

- "progressive lenticular degeneration," a familial, lethal neurological disease accompanied by cirrhosis
- Absent or impaired ATP7B function decreases biliary excretion of copper 

  toxic hepatocellular copper accumulation

  released into the bloodstream

  deposits in other organs (brain, kidneys, and cornea)
- Kayser–Fleischer (KF), sunflower cataracts, hemolysis/non-immune hemolytic anemia, low ALP
- Serum ceruloplasmin will be low, urine copper will be high
- Liver biopsy non-specific and can look like MAFLD, can get a copper weight

#### NAELDS WASTDS NASHS WASHS

#### ► NAFLD → MASLD

- ► NON-ALCOHOLIC FATTY LIVER DISEASE
- METABOLIC DYSFUNCTION ASSOCIATED STEATOTIC LIVER DISEASE

#### ► NASH→MASH

- ► NON-ALCOHOLIC STEATOHEPATITIS
- ► METABOLIC DYSFUNCTION ASSOCIATED STEATOHEPATITIS
- Met-ALD (metabolic and alcohol related associated liver disease)

#### MASLD/MASH

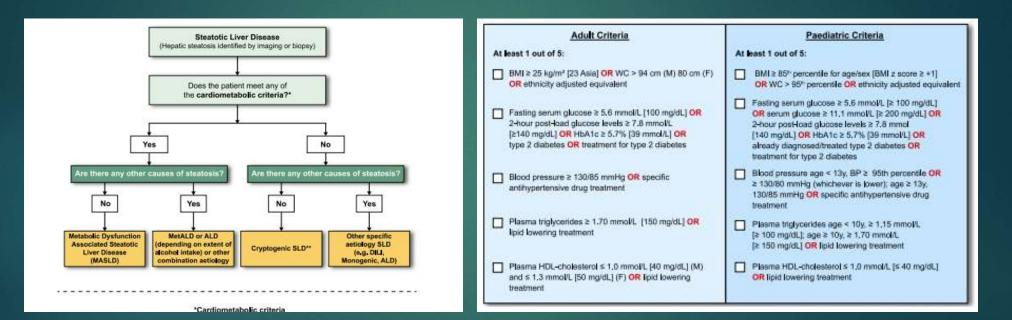

### SCORES TO DETERMINE IF YOU SHOULD BIOPSY SUSPECT MASH

- ► FIB-4: Age, AST, PLT, ALT
- APRI: AST and PLT
- NAFLD Fibrosis Score
- Fibrotic NASH Index (FNI): AST, HDL, Cholesterol, HbA1c
  - ► Fniscore.github.io

#### NAFLD (Non-Alcoholic Fatty Liver Disease) Fibrosis Score

Estimates amount of scarring in the liver based on several laboratory tests.

When to Use 🗸	Pearls/Pitfails 🗸	Why Use 🗸
Age		years
BMI	Norm: 20 - 25	kg/m²
mpaired fasting glucose/diabeti	es No O	Yes +1
ST	Norm: 15 - 41	U/L
цт	Norm: 1 - 35	U/L
latelet count	Norm: 150 - 3	50 × 10 <sup>3</sup> /µL <b>4</b>
lbumin	Norm: 3.5 - 5.	5 g/dL 与

#### AST to Platelet Ratio Index (APRI)

Determines the likelihood of hepatic fibrosis and cirrhosis in patients with hepatitis C.

When to Use 🤝	Pearls/Pitfalls 🗸	Why Use 🗸
AST	Norm: 15 - 41	u/L
AST upper limit of normal	40	U/L
Platelet count	Norm: 150 - 3	850 × 10³/μL <b>≤</b>

#### Treatments

- ► Vitamin E
- Pioglitazone
- ▶ Weight loss 10% in 6-12 months
- 2 Cups of Black Coffee daily
- ► Future hopes?

#### Fibrosis-4 (FIB-4) Index for Liver Fibrosis 🖄 Age specific use of FIB-4 Score Noninvasive estimate of liver scarring in HCV and HBV patients, to assess need for biopsy. Suspected NAFLD When to Use 🗸 Pearls/Pitfalls 🗸 Why Use 🗸 Age, years Age ≤35 36-64 265 Use with caution in patients <35 or >65 years years old, as the score has been shown to be less reliable in these patients Use existing thresholds Use new thresholds AST Norm: 15-41 U/L <1.3 1.3-2.67 >2.67 <2.0 2.0-2.67 Aspartate aminotransferase £. . ALT 1 --------Norm: 1 - 35 U/L ······ Alanine aminotransferase Alternative fibrosis Advanced fibrosis\* Further Advanced fibrosis\* Platelet count Norm: 150 - 350 assessment excluded investigation likely × 10³/µL 🖕

>2.67

#### Works Cited

- 1. European Association for the Study of the Liver. EASL clinical practice guidelines on the management of acute (fulminant) liver failure. J Hepatol. 2017;66:1047-1081.
- 2. Hung AJ, Westbrook RH. Acute liver injury to liver failure what to do before calling the transplant team. British Society of Gastroenterology. https://www.bsg.org.uk/web-education-articles-list/liver-articles/acute-liver-injury-to-liver-failure-what-to-do-before-calling-the-transplant-team/
- 3. Sharma A, Nagalli S. Chronic Liver Disease. [Updated 2023 Jul 3]. In: StatPearls [Internet]. Treasure Island (FL): StatPearls Publishing; 2024 Jan-. Available from: https://www.ncbi.nlm.nih.gov/books/NBK554597/
- 4. Mitchell EL, Khan Z. Liver Disease in Alpha-1 Antitrypsin Deficiency: Current Approaches and Future Directions. Curr Pathobiol Rep. 2017;5(3):243-252. doi: 10.1007/s40139-017-0147-5. Epub 2017 Jul 10. Erratum in: Curr Pathobiol Rep. 2018;6(1):97. PMID: 29399420; PMCID: PMC5780543.
- 5. Mack, Cara L.\*, 1; Adams, David2; Assis, David N.3; Kerkar, Nanda4; Manns, Michael P.5; Mayo, Marlyn J.6; Vierling, John M.7; Alsawas, Mouaz8; Murad, Mohammad H.9; Czaja, Albert J.10. Diagnosis and Management of Autoimmune Hepatitis in Adults and Children: 2019 Practice Guidance and Guidelines From the American Association for the Study of Liver Diseases. Hepatology 72(2):p 671-722, August 2020. | DOI: 10.1002/hep.31065
- 6. Bacon, Bruce R.1; Adams, Paul C.2; Kowdley, Kris V.3; Powell, Lawrie W.4; Tavill, Anthony S.5. Diagnosis and management of hemochromatosis: 2011 Practice Guideline by the American Association for the Study of Liver Diseases. Hepatology 54(1):p 328-343, July 2011. | DOI: 10.1002/hep.24330
- 7. Schilsky, Michael L.1; Roberts, Eve A.2; Bronstein, Jeff M.3; Dhawan, Anil4; Hamilton, James P.5; Rivard, Anne Marie6; Washington, Mary Kay7; Weiss, Karl Heinz8; Zimbrean, Paula C.9. A multidisciplinary approach to the diagnosis and management of Wilson disease: 2022 Practice Guidance on Wilson disease from the American Association for the Study of Liver Diseases. Hepatology ():10.1002/hep.32801, December 7, 2022. | DOI: 10.1002/hep.32801
- 8. Federica Tavaglione, Oveis Jamialahmadi, Antonio De Vincentis, Sami Qadri, Mohammad Erfan Mowlaei, Rosellina Margherita Mancina, Ester Ciociola, Simone Carotti, Giuseppe Perrone, Vincenzo Bruni, Ida Francesca Gallo, Dario Tuccinardi, Cristiana Bianco, Daniele Prati, Silvia Manfrini, Paolo Pozzilli, Antonio Dicardi, Marco Caricato, Hannele Yki-Järvinen, Luca Valenti, Umberto Vespasiani-Gentilucci, Stefano Romeo, Development and Validation of a Score for Fibrotic Nonalcoholic Steatohepatitis, Clinical Gastroenterology and Hepatology, Volume 21, Issue 6, 2023, Pages 1523-1532.el , ISSN 1542-3565, https://doi.org/10.1016/j.cgn.2022.03.044.
- 9. Wai CT, Greenson JK, Fontana RJ, Kalbfleisch JD, Marrero JA, Conjeevaram HS, Lok AS. A simple noninvasive index can predict both significant fibrosis and cirrhosis in patients with chronic hepatitis C. Hepatology. 2003 Aug;38(2):518-26. doi: 10.1053/jhep.2003.50346. PMID: 12883497.
- 10. Angulo P, Hui JM, Marchesini G, Bugianesi E, George J, Farrell GC, Enders F, Saksena S, Burt AD, Bida JP, Lindor K, Sanderson SO, Lenzi M, Adams LA, Kench J, Therneau TM, Day CP. The NAFLD fibrosis score: a noninvasive system that identifies liver fibrosis in patients with NAFLD. Hepatology. 2007 Apr;45(4):846-54. doi: 10.1002/hep.21496. PMID: 17393509.
- 11. Sterling RK, Lissen E, Clumeck N, Sola R, Correa MC, Montaner J, S Sulkowski M, Torriani FJ, Dieterich DT, Thomas DL, Messinger D, Nelson M; APRICOT Clinical Investigators. Development of a simple noninvasive index to predict significant fibrosis in patients with HIV/HCV coinfection. Hepatology. 2006 Jun;43(6):1317-25. doi: 10.1002/hep.21178. PMID: 16729309.
- 12. Rinella, Mary E.1; Lazarus, Jeffrey V.2.3; Ratziu, Vlad4; Francque, Sven M.5.6; Sanyal, Arun J.7; Kanwal, Fasiha8.9; Romero, Diana2; Abdelmalek, Manal F.10; Anstee, Quentin M.11,12; Arab. Juan Pablo 13,14,15; Arrese, Marco 15,16; Bataller, Ramon 17; Beuers, Ulrich 18; Boursier, Jerome 19; Bugianesi, Elisabetta 20; Byrne, Christopher D.21,22; Castro Narro, Graciela E.16,23,24; Chowdhury, Abhijit25,26; Cortez-Pinto, Helena 27; Cryer, Donna R.28; Cusi, Kenneth 29; El-Kassas, Mohamed 30; Klein, Samuel 31; Eskridge, Waynes2; Fan, Jiangao 33; Gawrieh, Samer 34; Guy, Cynthia D.35; Harrison, Stephen A.36; Kim, Seung Ub37; Koot, Bart G.38; Korenjak, Marko39; Kowaley, Kris V.40; Lacaille, Florence 41; Loomba, Rohif 42; Mitchell-Thain, Robert 43; Morgan, Timothy R.44,45; Powell, Elisabeth E.46,47,48; Roden, Michael 49,50,51; Romero-Gómez, Manuel 52; Silva, Marcelo53; Singh, Shivaram Prasad 54; Sookoian, Silvia C.15,55,56; Spearman, C. Wendy 57; Tiniakos, Dina 11,58; Valenti, Luca 59,60; Vos, Miriam B.61; Wong, Vincent Wai-Sund62; Xanthakos, Stavrad3; Yilmaz, Yusuf 44; Younossi, Zobiaris 5,66,67; Hobbs, Ansley2; Villota-Rivas, Neuree, Philip N69,70; on behalf of the NAFLD Nomenclature consensus group. A multisociety Delphi consensus statement on new fatty liver disease nomenclature. Hepatology ():10.1097/HEP.000000000000520, June 24, 2023. | DOI: 10.1097/HEP.0000000000000520